Skeletal System

Department of Radiology & Imaging



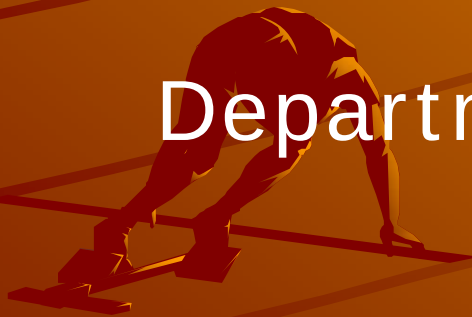

Linear Skull Fracture

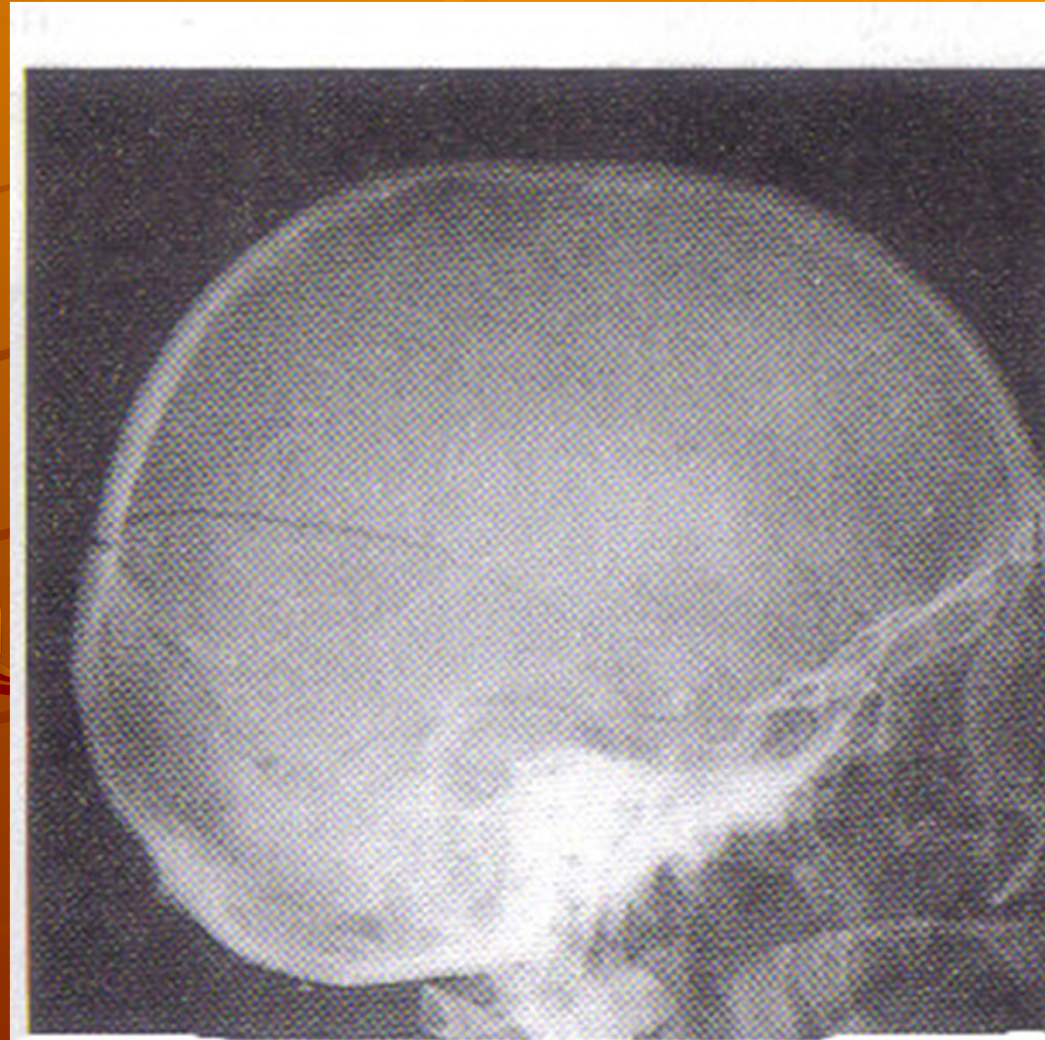

Linear Skull Fracture



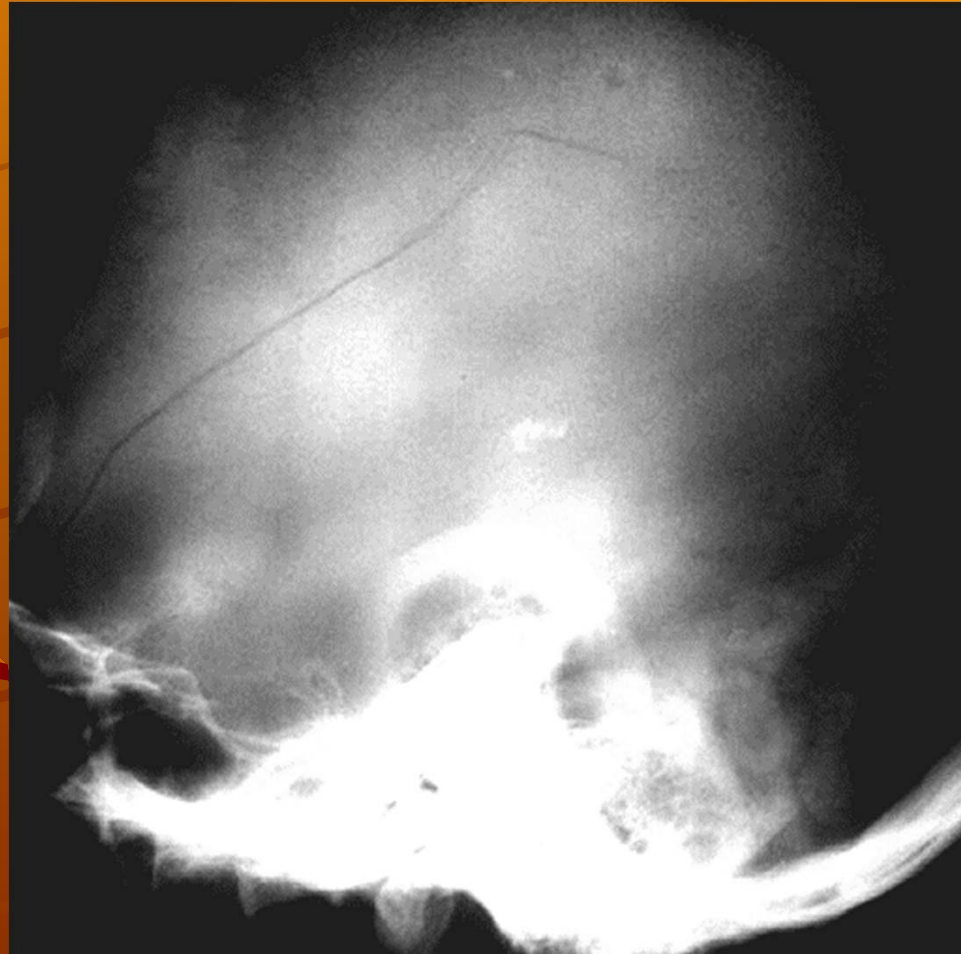

Depressed skull fracture

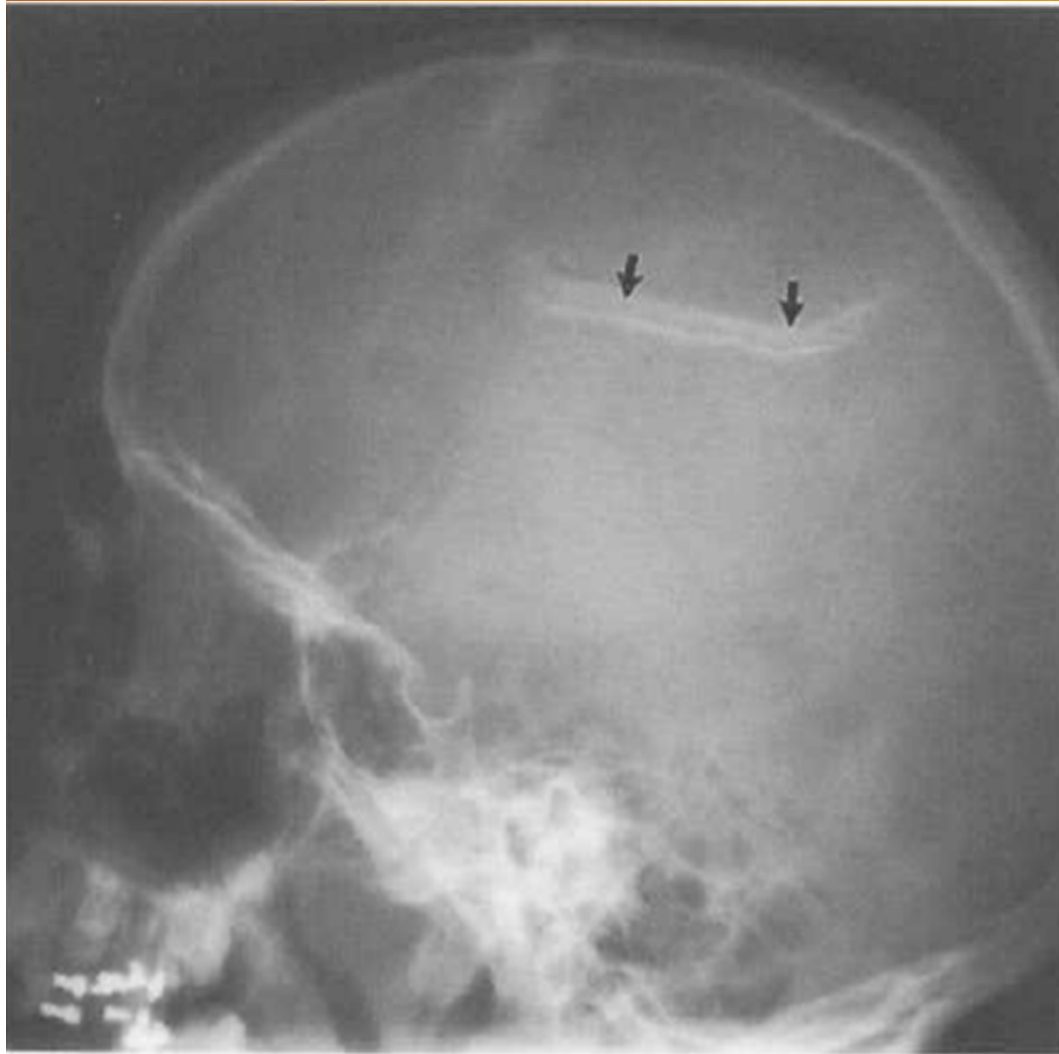

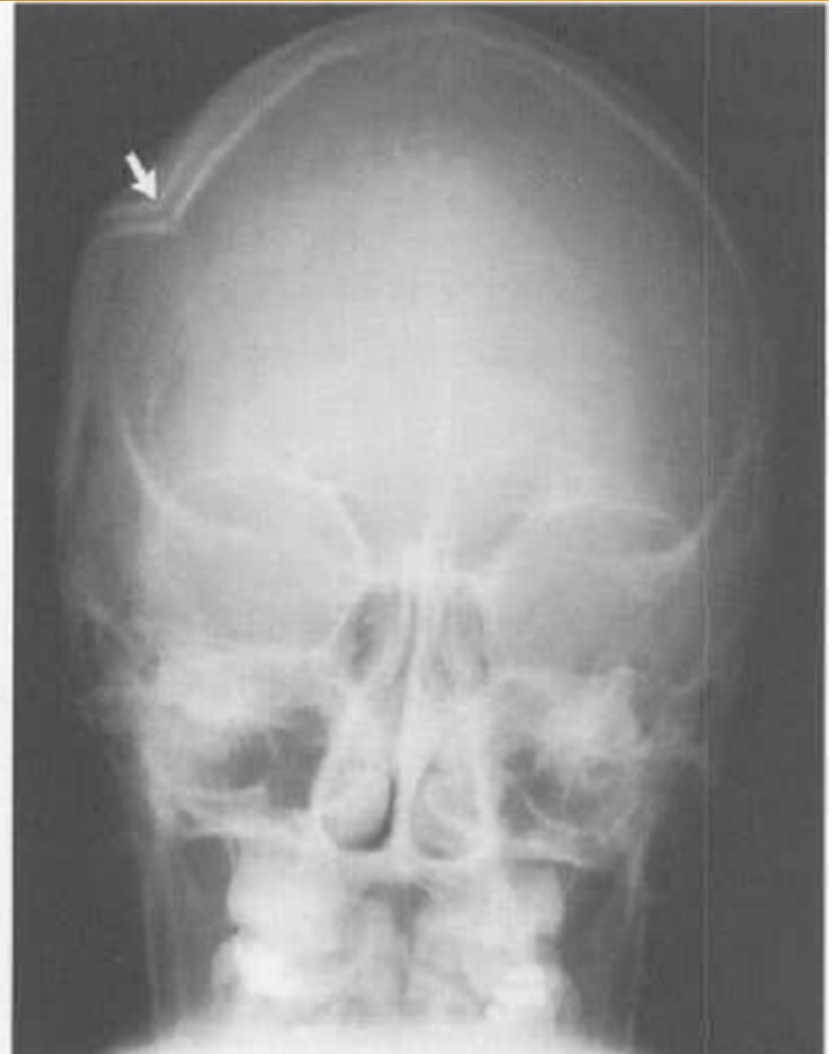

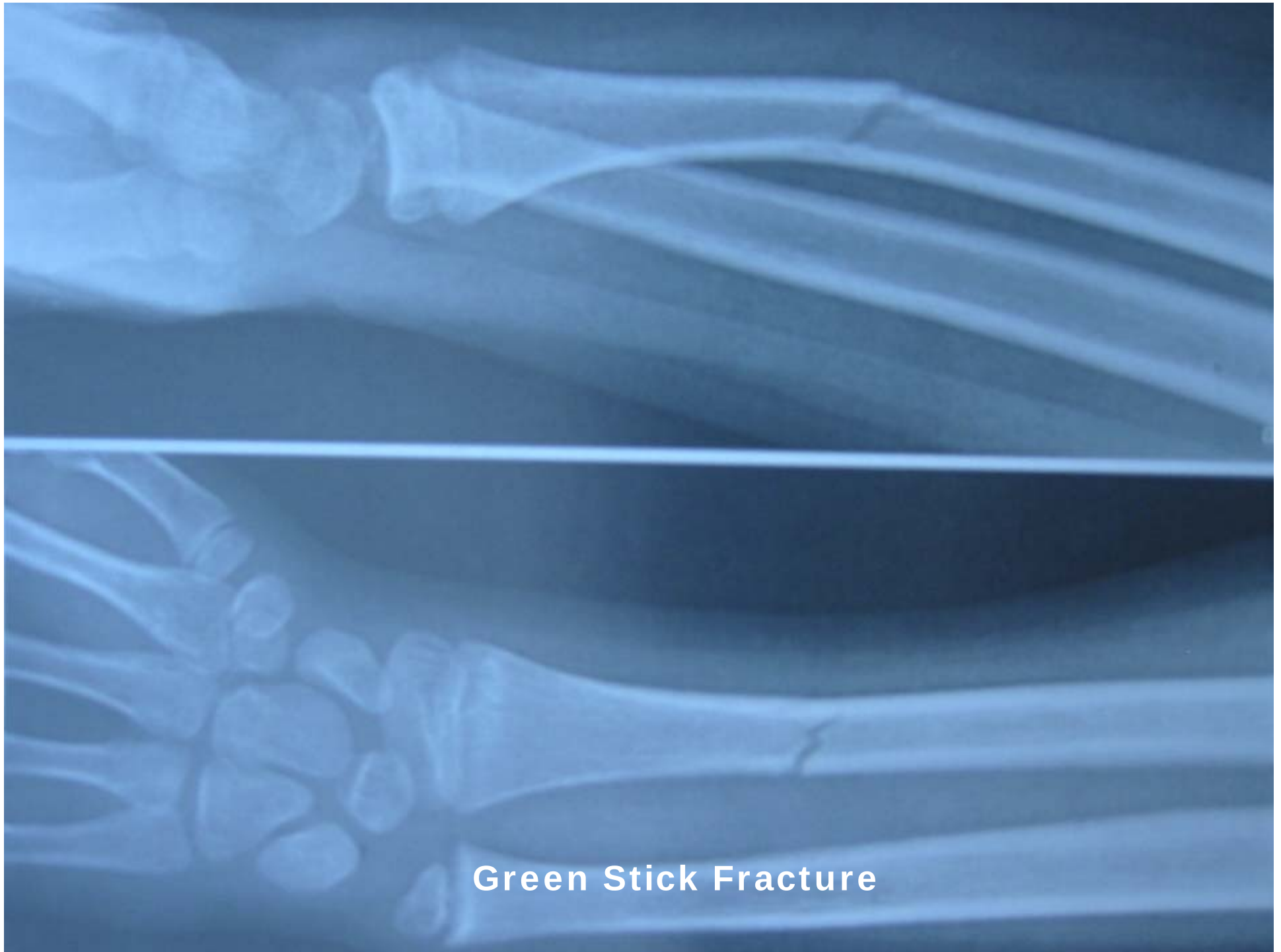

Green Stick Fracture



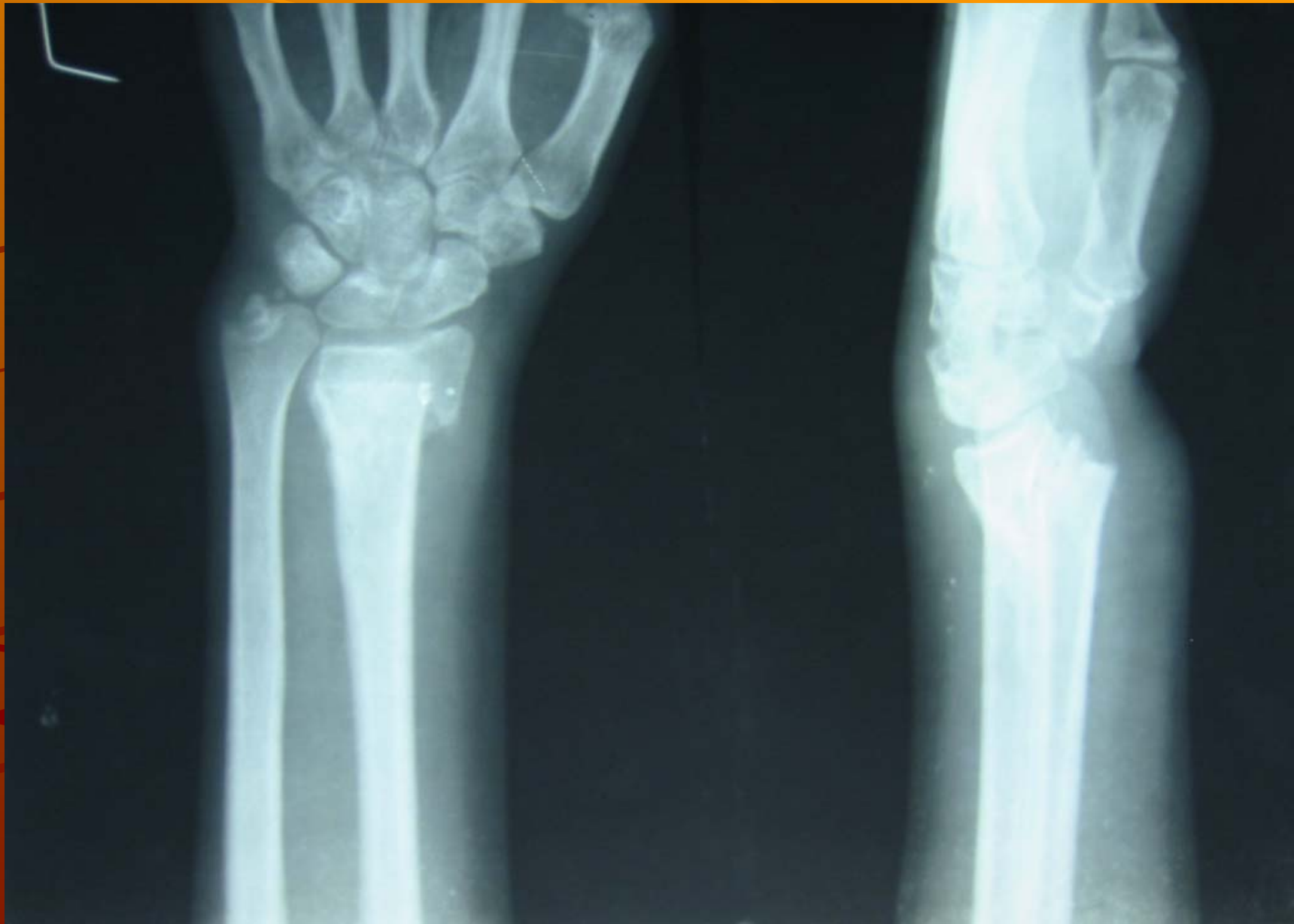

Colles' Fracture



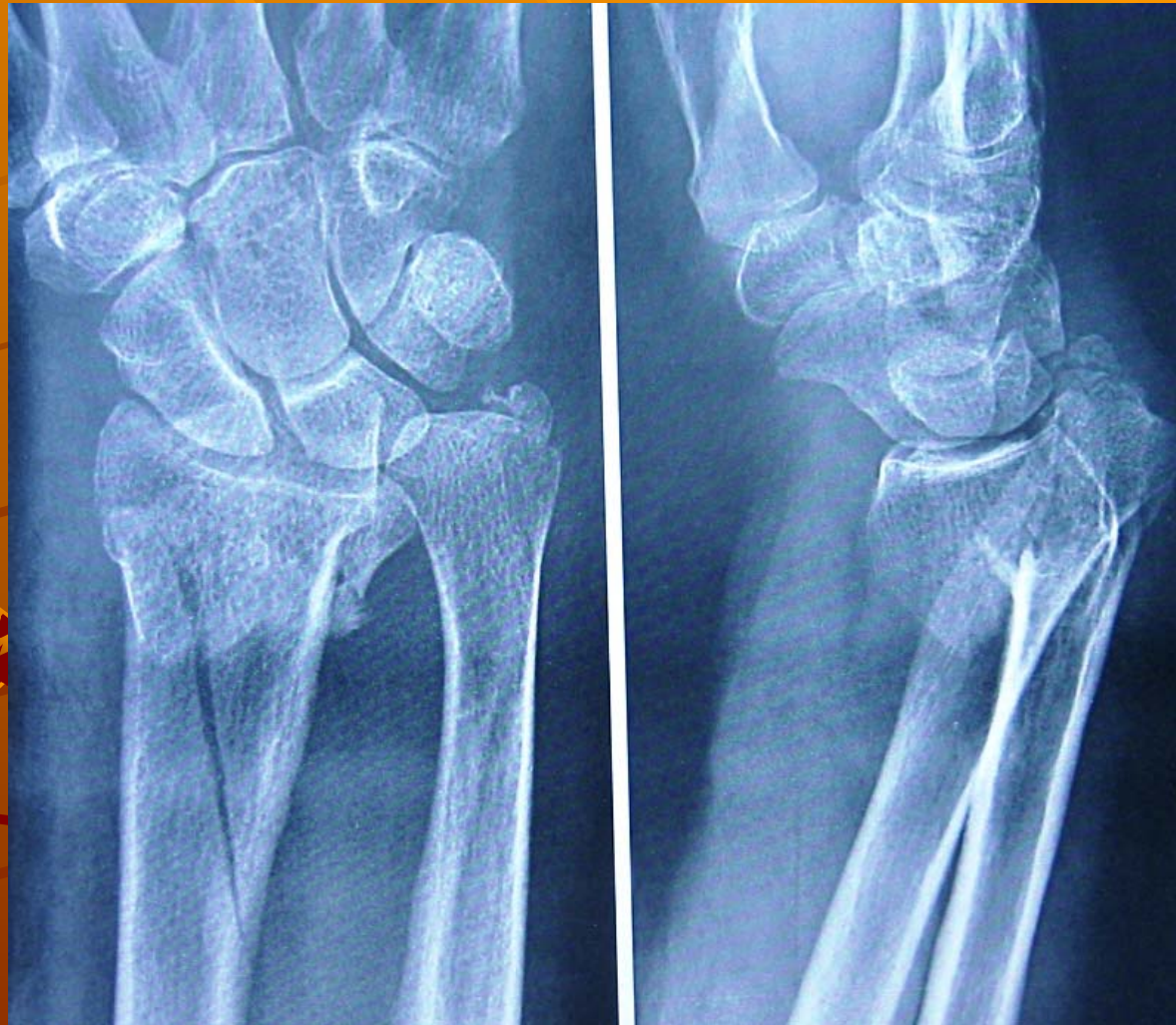

Smith Fracture

◆ Colles's Fracture

- ✓ radial fracture in distal 2cm +/- ulnar styloid fracture
- ✓ Dorsal displacement of distal fragment
- ✓ Dinner-fork deformity

◆ Smith Fracture

- ✓ Distal radial fracture
- ✓ Ventral displacement of fragment
- ✓ Radial deviation of hand
- ✓ Garden spade deformity



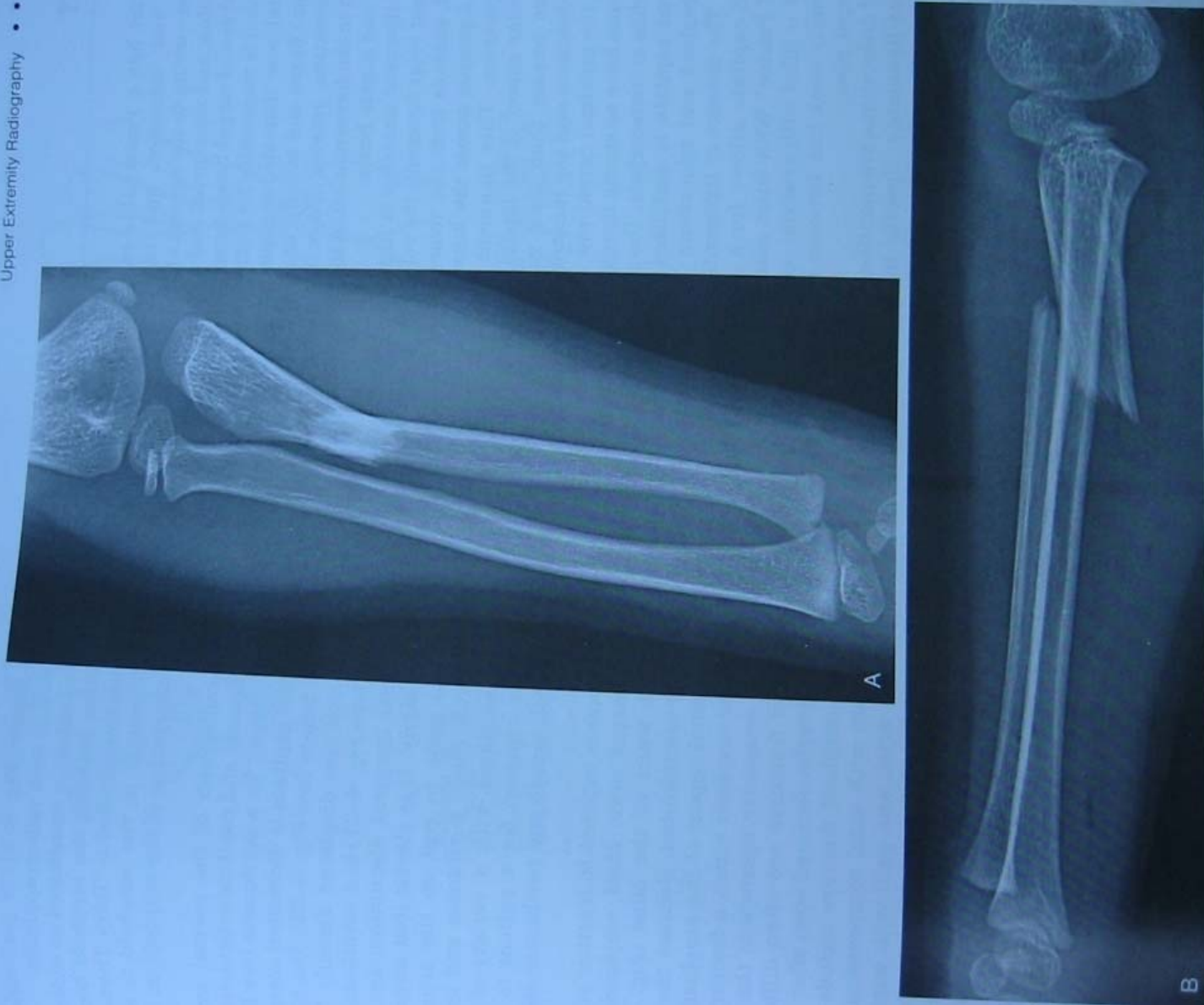

Figure 6-17

Monteggia Fracture

◆ Monteggia Fracture

- ✓ Anteriorly angulated proximal ulnar fracture
+ anterior dislocation of radiohumeral joint

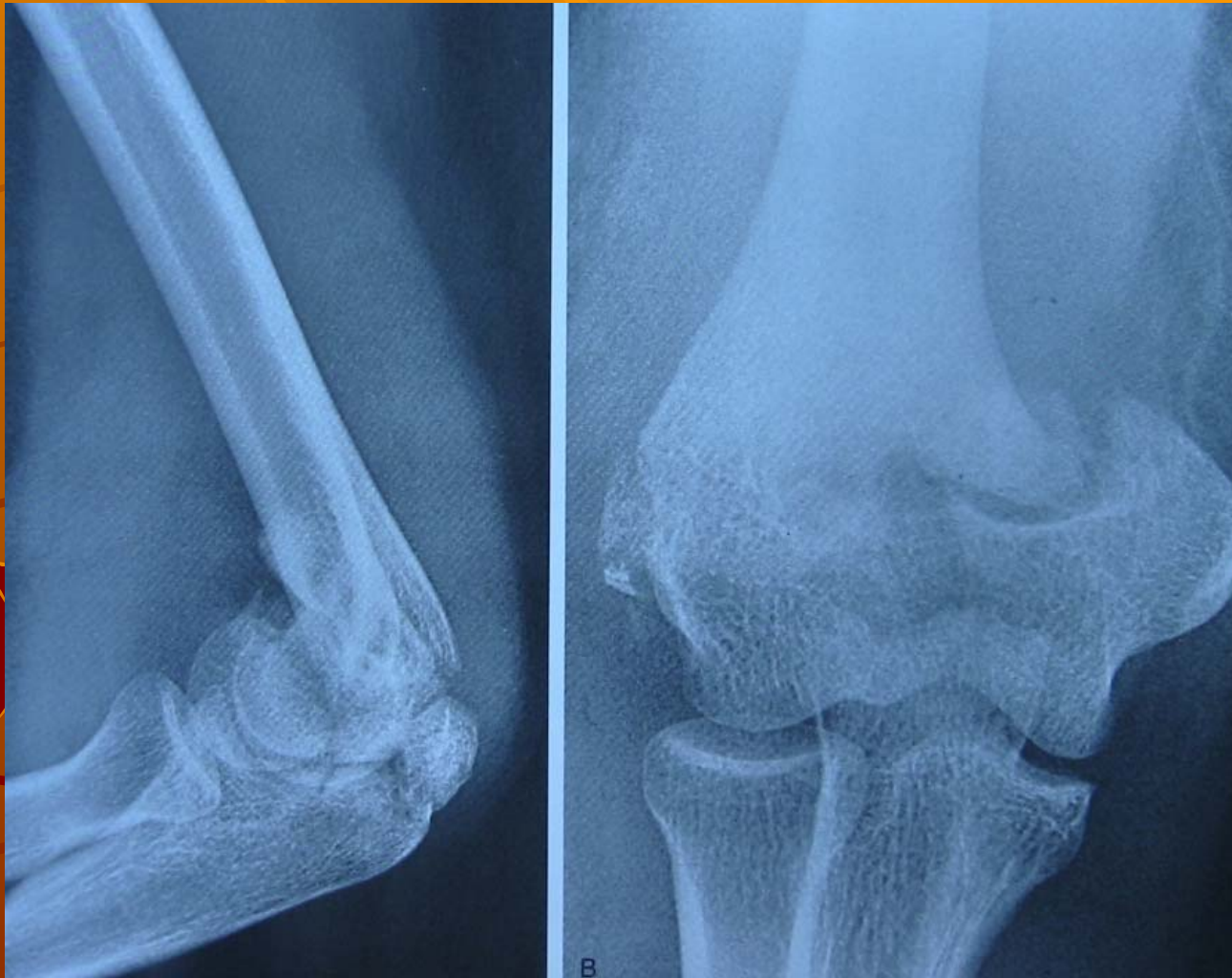

Supracondylar Fracture

Elbow dislocation

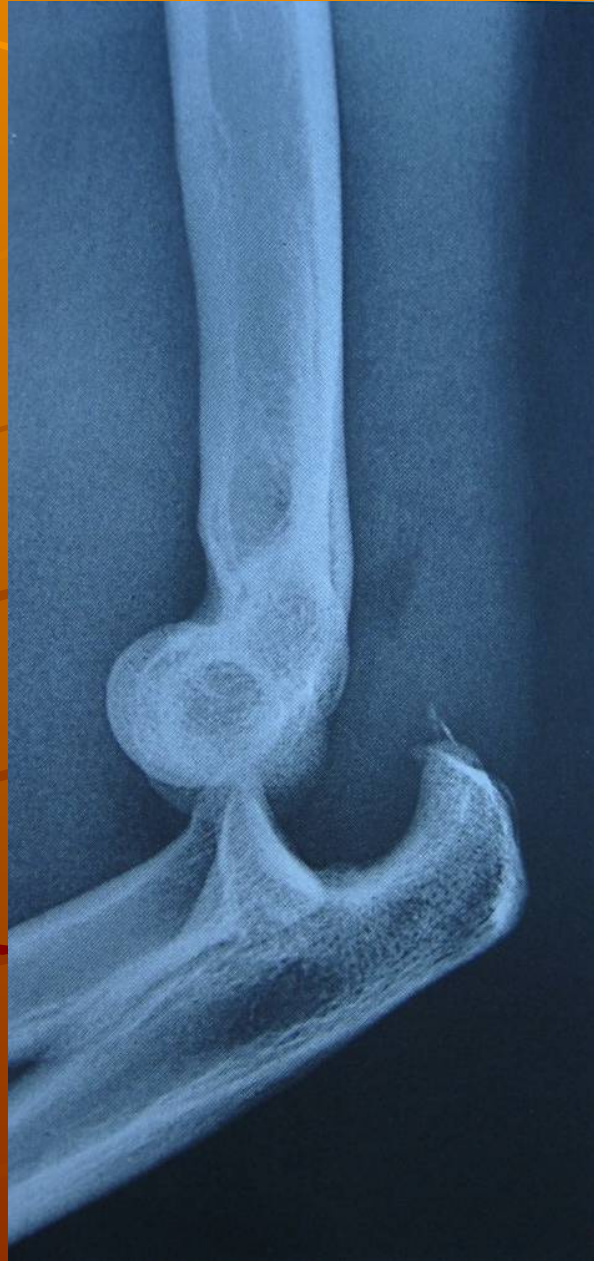

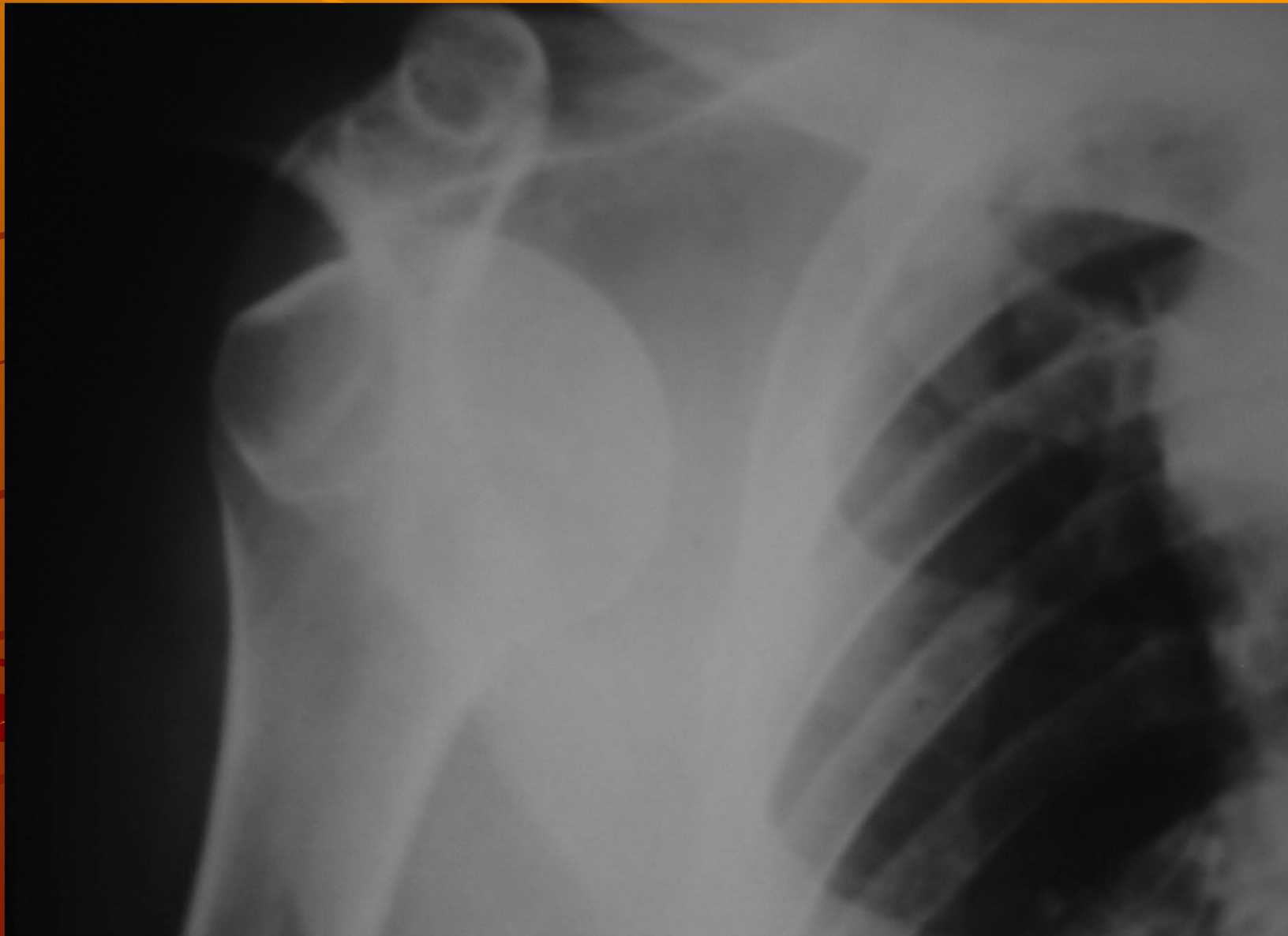

Shoulder Dislocation

Compressed # T12 →





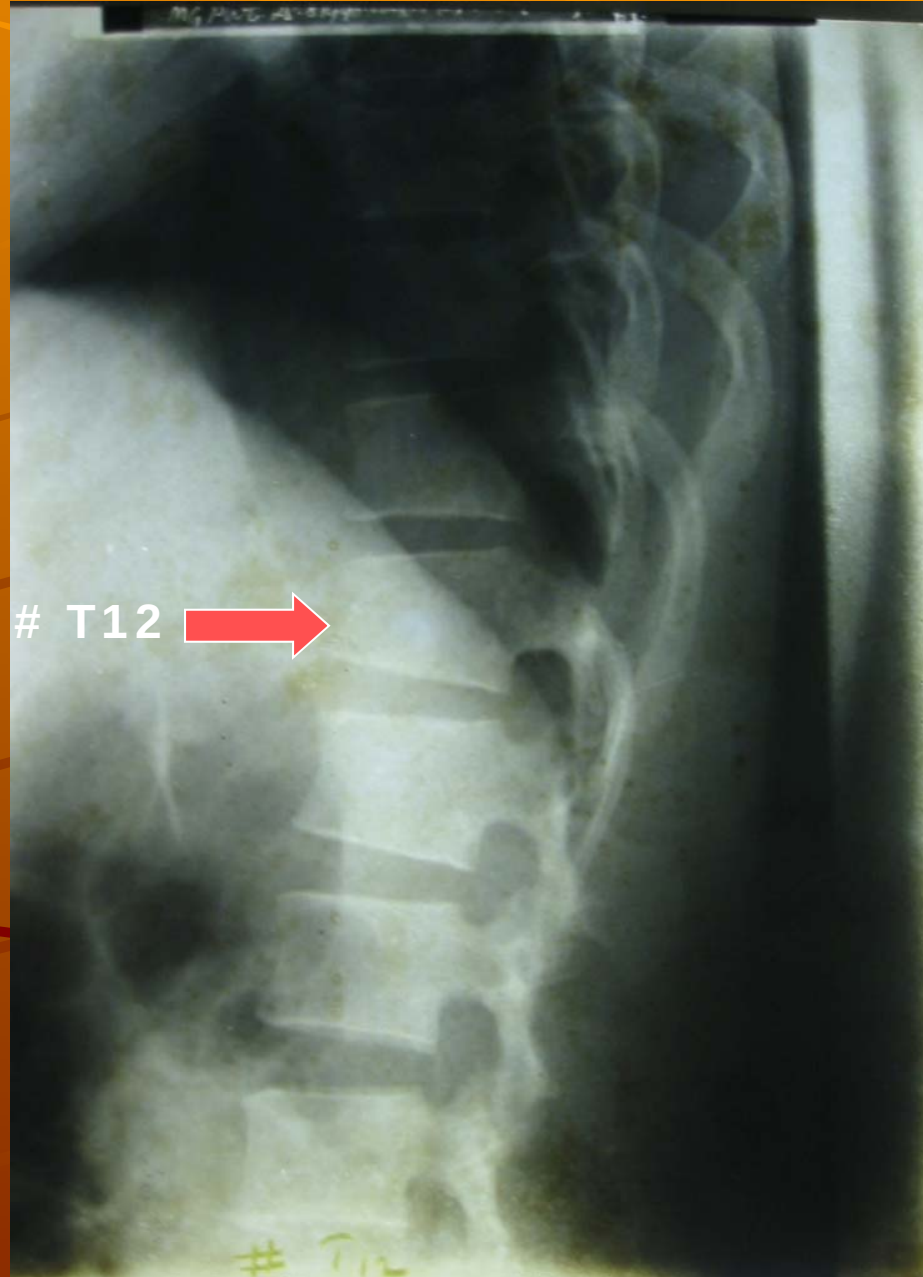

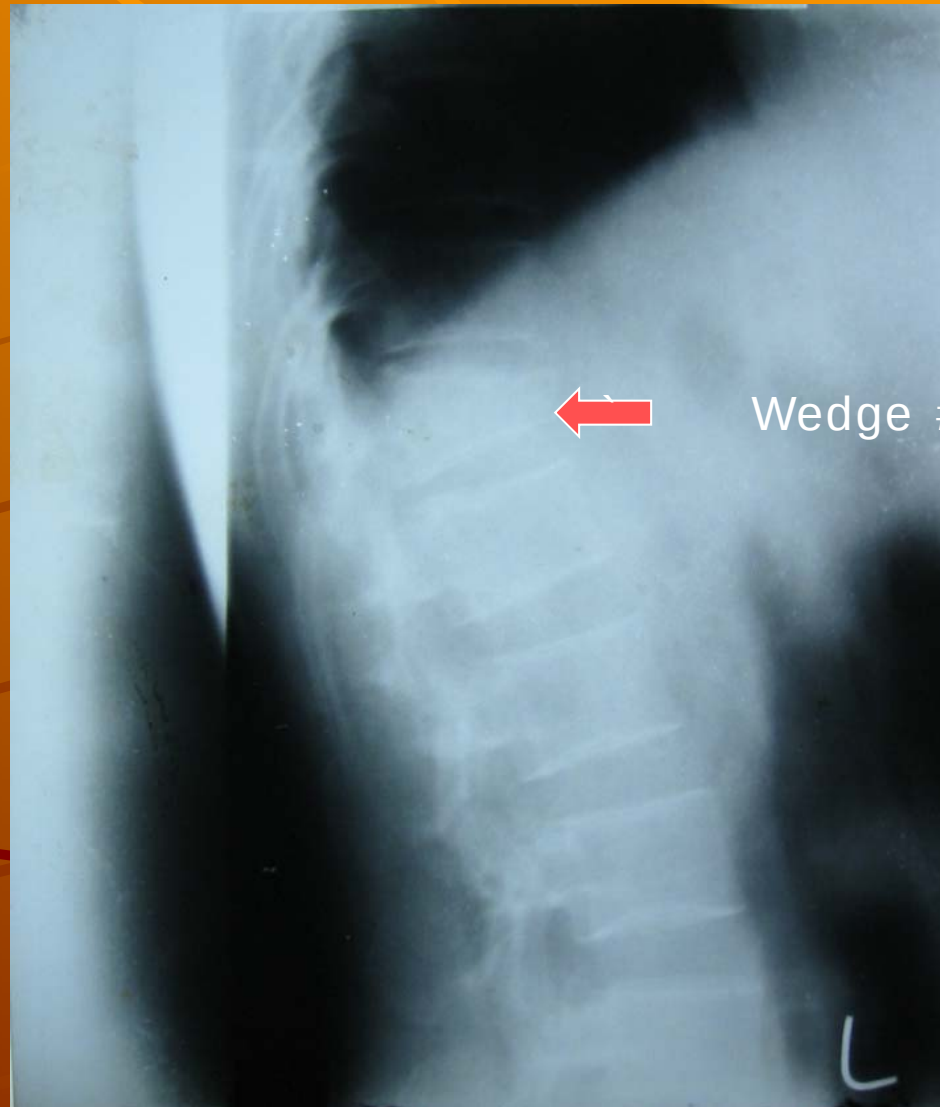

Wedge # T12





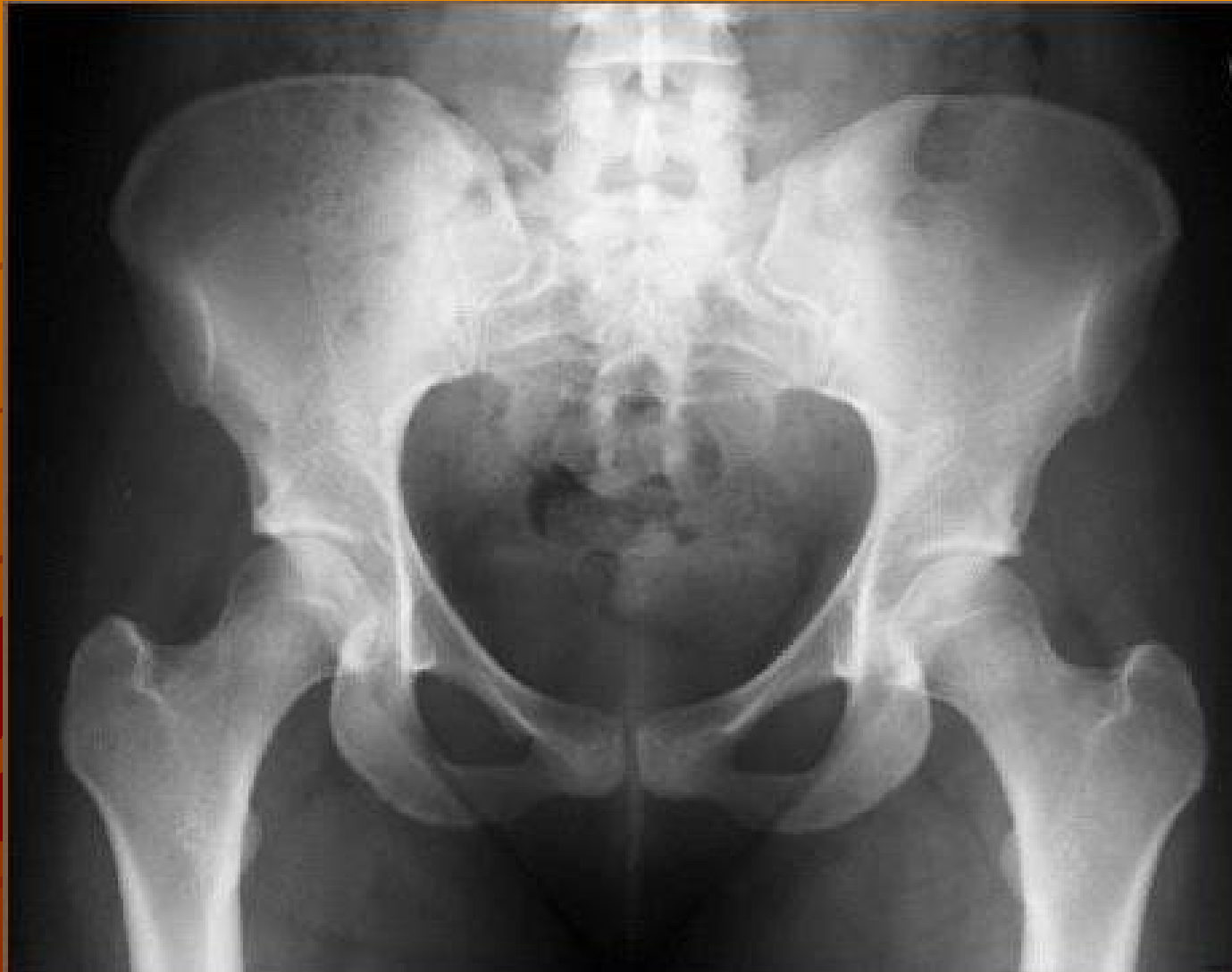

Normal Hip



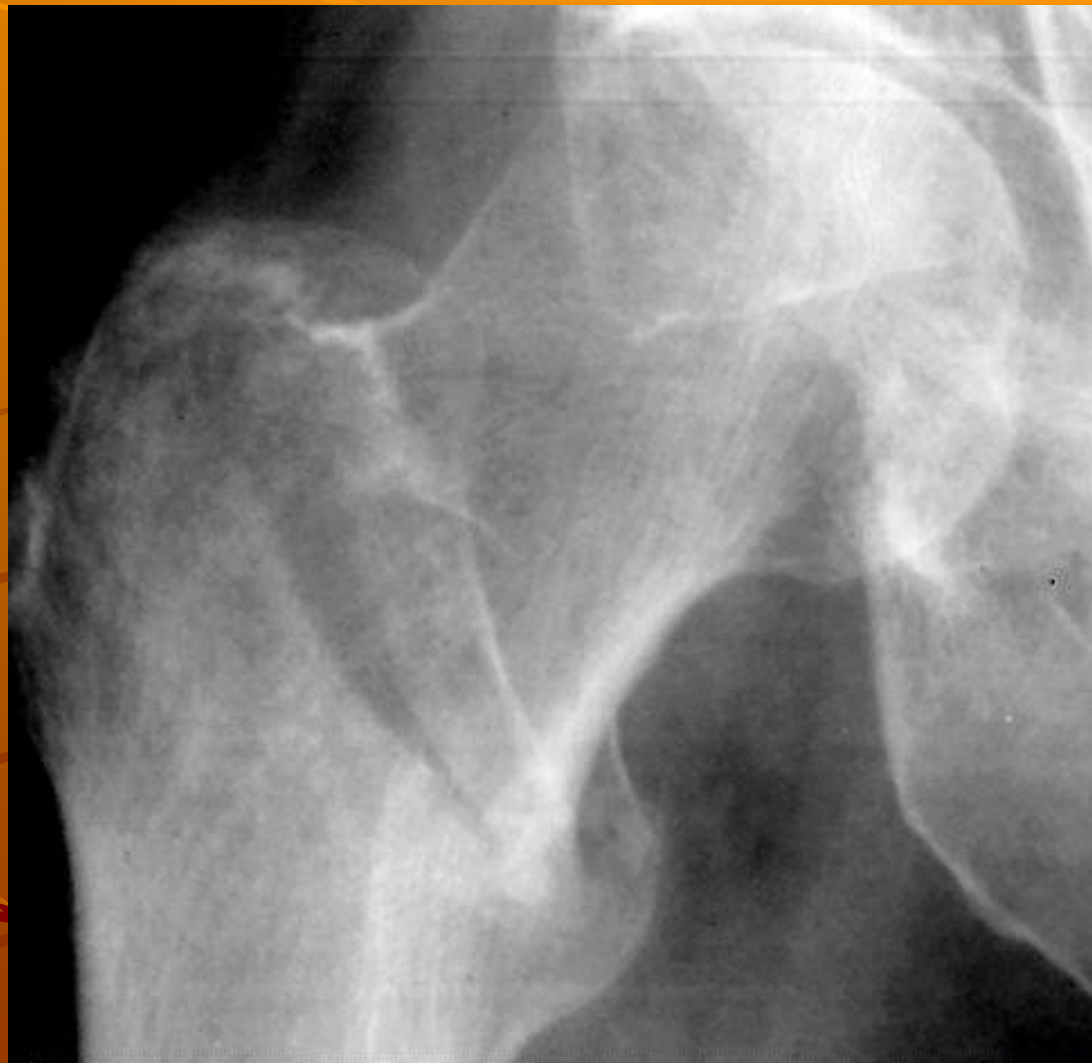

Intertrochantric #



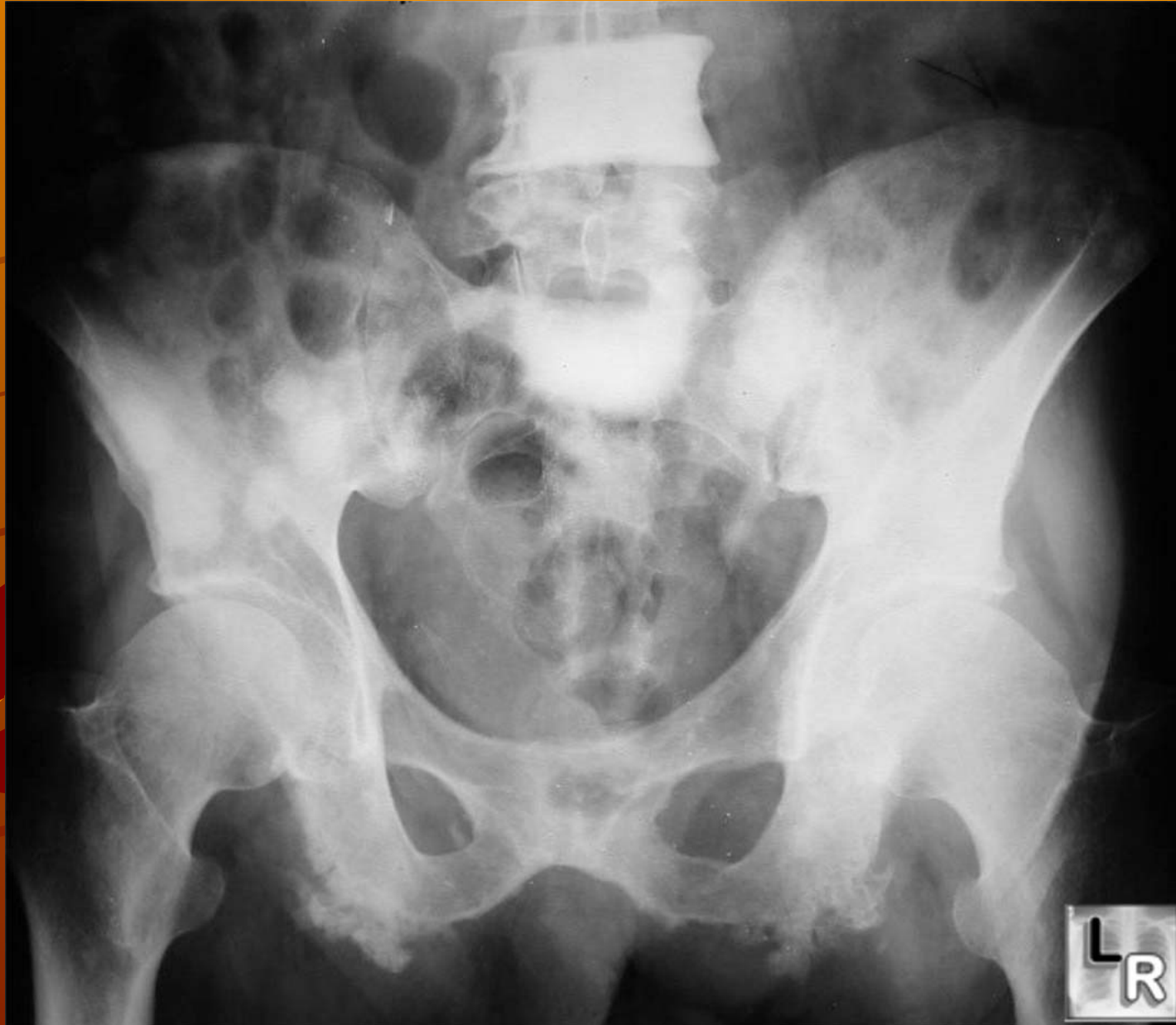

Osteoblastic Metastasis

End of Presentation



Thank You!